



Review

The toxicity and adverse effects of selected drugs in animals – overview

Z. Siroka, Z. Svobodova

University of Veterinary and Pharmaceutical Sciences, Faculty of Veterinary Hygiene and Ecology, Department of Public Veterinary Health and Toxicology, Palackeho 1/3, 612 42 Brno, Czech Republic

Abstract

Therapeutic products quite often are causes of poisoning in both small and large animals. Drug poisonings in animals occur commonly due to off-label use of medicines, wrong dosage, negligence, accidental ingestion and deliberate poisonings. Toxicity of veterinary drugs may become evident also in therapeutic doses when adverse effects may occur. The aim of this review is to inform veterinary specialists about both veterinary and human drugs, specifically antiparasitics, non-steroidal anti-in-flammatory drugs and other medicinal substances, which are most often reported to cause acute poisonings or adverse reactions in animals and to contribute to their broader knowledge and more accurate use of medicines, improving instructions to the animal owners and, hopefully, decrease the incidence of drug poisonings in animals.

Key words: poisoning, antiparasitics, analgesics, NSAIDs, pharmacovigilance

Introduction

Medicines often are causes of poisoning in both small and large animals. Unfortunately, exact statistics cannot be given as in many countries no central register of poisoning cases in animals exists. Generally it is expected that drug intoxications can constitute 10-30% of poisonings in animals (Xavier et al. 2002, Kupper et al. 2010). Species affected are mainly dogs, cats and other companion animals, less is reported for farm animals (Muntener et al. 2010). Drugs most often reported as a cause of poisoning or adverse effects are antibiotics, antiparasitics and non-steroidal anti-inflammatory drugs (Xavier et al. 2002, Muntener et al. 2010). Antibiotics are not covered in this review due to the limited space and existence of many literature sources on this issue.

Drug poisonings in animals can have many causes. Verv often it is an off-label use of medicines (application of veterinary product to a non-target animal species or application for a different indication than is mentioned in the summary of product characteristics, application of human drugs), wrong dosage (overdose), but also owner's negligence or unfamiliarity with the drug and proper drug handling. Another common reason of such poisonings is accidental ingestion of both human and veterinary medicines inappropriately stored in the reach of, especially, pet animals. In the worst cases deliberate poisonings of animals are revealed. Symptoms of poisoning reflect the type of the toxicity of the substance and mechanism of its action. Due to the fact that both veterinary and human drugs are responsible for toxic and adverse effects occurring in animals, both of the categories are

Correspondence to: Z. Siroka, e-mail: sirokaz@vfu.cz, tel.: +420 541 562 784



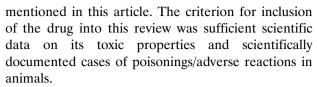

Nowadays, cases of acute drug poisonings decrease in number, especially in large animals, but are still very important as they represent acute life-threatening situations and must be solved immediately, what imposes high requirements on the knowledge and abilities of veterinarians.

A new type of drug poisoning is a chronic exposure to very low doses of medicines. This chronic intoxication or chronic action of drugs is possible due to the fact that the environment is contaminated with traces of hundreds of medicinal substances which are deposited in soil, sediments, occur in water and consequently enter food chain - can be found in plants and animals which serve as a food source. This contamination occurs due to an enormous consumption of drugs, improper knowledge of their behaviour in the environment and inefficiency of waste water treatment processes to decompose or remove them from water (Al-Ahmad et al. 1999, Fent et al. 2006, Crouse et al. 2012). Of course, these chronic expositions to medicines rarely lead to death or highly significant health problems, but can alter animals health condition, can influence birth rates, weight gains and milk yield. And, last but not least, the presence of these substances (often inducers or inhibitors of many important enzymes) in the animal organism can lead to interactions with other medicinal substances administered to the animals or with internal biochemical processes.

Toxicity of veterinary drugs becomes evident also in cases when therapeutic doses for appropriate indication are used. Many drugs may have adverse effects ranging from mild health complications to life-threatening conditions. These effects occur upon individual sensitivity of animals and can be consequence of known toxicity of the drug or of individual or idiosyncrastic reaction. Monitoring of such effects, including off-label or wrong use of veterinary medicines, comes under the competence of state authorities responsible for pharmacovigilance. Unfortunately, general experience is that veterinarians and general public do not cooperate well in this field although reporting of adverse effects to the responsible authorities is often decreed by the law.

The aim of this review is to inform veterinary specialists about possible toxic properties of both veterinary and human drugs, specifically antiparasitics, non-steroidal anti-inflammatory drugs and other medicinal substances, which are most often reported to cause acute poisonings or adverse reactions in animals.

Drugs most frequently involved in poisonings and adverse reactions

Antiparasitic agents

Benzimidazoles

Benzimidazoles are widely used popular anthelmintics used in various animal species which main negative effect is caused by their toxicity to bone marrow and gut mucosa. This toxicity occurs due to their inhibition of mitosis, even though differences between worm (target organism) and mammalian tubulin exist (Gozalo et al. 2006). Bone marrow toxicity was described in several animal species, including dogs, cats, people, porcupines (Gary et al. 2004, Weber et al. 2006, Hsu 2008), and certain avian species appear to be especially sensitive (Weber et al. 2002, Bonar et al. 2003, Gozalo et al. 2006).

In cats also mental changes were noted after overdose (Plumb 1999). Moreover, oxfendazole shows testicular toxicity in laboratory animals (Okamura et al. 2004). Thiabendazole is nephrotoxic (Tada et al. 2001), can cause haemosiderosis and liver damage (Tada et al. 1996). Lethargy and hair loss are other adverse effects described after thiabendazole administration in dogs, a very rare complication might be also a toxic epidermal necrolysis. Dachshunds are reported to be particularly susceptible to it (Plumb 1999).

Benzimidazoles pose a risk if released into water as they show developmental toxicity to fish and aquatic invertebrates (Oh et al. 2006, Carlsson et al. 2011). Developmental damage was revealed for several substances also in laboratory animals (Teruel et al. 2003, Yoshimura 2003, El-Makawy et al. 2006) thus administration of benzimidazole derivates to pregnant animals should be considered carefully.

Cytochrome P450 isoenzymes are influenced by benzimidazole anthelmintics (Asteinza et al. 2000, Baliharova et al. 2004, Price et al. 2004), so the pharmacological consequences of the possible induction or inhibition and complications in co-treatment with other substances must be taken into consideration.

Levamizole

Levamizole is used both as an anthelmintic and immunomodulator. It is considered a drug with narrow therapeutic index and many possible adverse and toxic effects. These negative effects are stimulation of nicotinic acetylcholine receptors and subsequent decreased convulsions threshold (Rehni and Singh 2010), paralysis of respiratory muscles, and asphyxia (Hsu 2008). Toxic and adverse effects can develop in



The toxicity and adverse effects...

most of the animal species, mainly neurotoxicity has been reported. In dogs also pulmonary oedema and allergic skin reactions were described. In overdose even death due to respiratory failure is possible (Plumb 1999). In higher doses it induces gastric haemorrhage, bloody vomiting and colic in dogs. Laboratory examinations revealed decreased number of erythrocytes, haematocrit, haemoglobin, increased activity of liver enzymes and urea level in the serum, as well as metabolic alkalosis (Gokce et al. 2004). In lower doses levamizole may have negative effect on pregnancy rates, probably by stimulating intrauterine immunity (Pancarci et al. 2007). Its misapplication can have severe consequences as intravenous application leads to bradycardia and prolongation of QT interval (Uzlu et al. 2007).

Macrocyclic lactones - avermectins and milbemycins

Macrocyclic lactones are anti-endectoparasitic substances widely used in large animals and some of them also in the medicine of pet animals. Mainly ivermectin, but also the others, cause quite a broad spectrum of adverse effects and are very problematic if overdosed or applied in non-target species.

Ivermectin is contraindicated in pet animals. Poisonings have been described in many dog breeds and also in cats. Ivermectin is the drug probably most commonly associated with multi-drug resistance (MDR1) gene mutation in dogs. MDR1 gene codes P-glycoprotein responsible for the drug efflux from brain. This mutation appears mainly in collie and related lineage breeds (Neff et al. 2004). The higher permeability of blood-brain barrier to certain drugs allows ivermectin to enter central nervous system and is responsible for the development of neurological adverse effects (Hsu 2008). Collies suffering from ivermectin toxicity require very long time to recover - up to 3 weeks. Ataxia, disorientation, obtundation, bradycardia, mydriasis, and hypersalivation are common signs of poisoning in them. Stupor and coma were observed in severely affected dogs (Hopper et al. 2002). Temporary blindness can appear with retinal oedema being responsible for this transient condition in dogs (Kenny et al. 2008). Unfortunately, ivermectin toxicity was described even in dogs probably without mutation in MDR1 (German shepherd, Labrador retriever, greyhound, Chihuahua, pitbull terrier, dachshund, Jack Russell, beagle and others) (Merola et al. 2009). In cats the signs differ a little bit. Paradoxically agitation, tremors, wall-climbing, limb paresis, decrease or absence of ocular reflexes and blindness were described. Ivermectin has to be given carefully to birds in which lethargy, anorexia and deaths were seen (Plumb 1999). In horses depression, ataxia, muscle fasciculation, mydriasis, decreased pupillary reflexes were noted (Swor et al. 2009). Ivermectin poisoning is described in zebra too, with signs similar to those in overdosed horses – ataxia, transient blindness, depression (Hautekeete et al. 1998). Treatment is complicated and administration of neostigmine is possible but is not always successful (Muhammad et al. 2004).

Doramectin is used off-label in dogs and in sensitive breeds and individuals with MDR1 mutation it has the same toxic effects as ivermectin (Yas-Natan et al. 2003, Geyer et al. 2007). Moxidectin has been reported to cause severe clinical signs similar to other avermectins after its overdose in horses (Khan et al. 2002).

Fipronil

Fipronil from the group of phenylpyrazoles is considered quite a safe antiparasitic substance, but still cases of its toxicity are reported. Even though the substance itself has the affinity specific to insect γ -aminobutyric acid GABA_A receptors, its metabolites generated by cytochrome P450 are more toxic and their toxicity partially loses its species specificity (Hainzl et al. 1998). In dogs and cats, for which the products are registered, it often causes local alopecia at the place of administration, pruritus of skin and also neurological signs (www.apvma.gov.au).

Fipronil is contraindicated in rabbits as the fatalities and cases with adverse effects like severe lethargy, depression and inappetence occurred (Webster 1999). Guinea pigs seem to be very sensitive to fipronil too.

Apoptosis-inducing effect of fipronil was confirmed in vitro, with products of degradation or metabolism having even stronger effect (Vidau et al. 2011). In rats disturbances in thyroxine metabolism and elimination were observed, but the effect seems to be limited to this species, as in other animals this effect was only minimal (Leghait et al. 2010). In studies on rats, fipronil was confirmed to alter estradiol and progesterone levels and cause adverse reproductive effects (Ohi et al. 2004). Fipronil has the potential to interact with a wide range of xenobiotics or endogenous chemicals that are cytochrome P450 3A4 substrates, thus there is a possibility of eliciting interactions with concurrently administered drugs (Tang et al. 2004).

Fipronil is highly toxic to fish and water invertebrates. Its lethal doses are very low. Fipronil accumulates in fish body and causes developmental toxicity (http://nepis.epa.gov, Stark and Vargas 2005, Stehr et al. 2006). Secondary toxicity of fipronil to lizards fed with contaminated insects was described (Peveling and Demba 2003).

Pyrethrins and pyrethroids

Pyrethrins are naturally occurring substances extracted from *Chrysanthemum cinerariifolium*. Pyrethroids are synthetic analogues of pyrethrins and both are neurotoxic. Their sites of action are mainly sodium channels in nervous tissue and muscle. We distinguish two types of pyrethroids – type I called also T (tremor) and type II called CS (choreoathetosis and salivation). Type II is considered more toxic (Anadon et al. 2009).

They are used as insecticides in agriculture, households and veterinary medicine. Their use as antiparasitic agents is broad, their toxicity to many animal species is low because of their rapid metabolism and excretion. But there are some exceptions, mainly for fish which are in danger if the agents are used near water sources in nature, or in spaces where uncovered aquarium is placed in households. Another species which is extremely sensitive to some pyrethrins and pyrethroids is cat, due to the lack of the metabolising enzyme glucuronosyl transferase (Hsu 2008, Anadon et al. 2009). Cats are also at risk of secondary exposure after the contact with pyrethroid-treated dogs and other pets (Sutton et al. 2007).

In cats poisoning by permethrin formulations used for dogs is probably the most common. Based on the retrospective studies, clinical signs of this poisoning may appear within 3 hours after exposure, but can be also delayed up to 72 hours, and involve tremors/muscle fasciculations, twitches, hyperaesthesia, seizures, pyrexia, ataxia, mydriasis and temporary blindness (Sutton et al. 2007, Boland and Angles 2010). During the treatment, complications such as hypothermia, electrolyte abnormalities, aspiration pneumonia, apnoea, cardiorespiratory arrest can appear. Care should be taken when administering benzodiazepines because of the reports on paradoxical reaction and increase in neurological signs in permethrin-poisoned cats. Pyrethroids cause extrapyramidal stimulation so the use of phenothiazine tranquilizers is prohibited. Death or euthanasia may be the consequence of permethrin poisoning in cats in up to 37% of cases (Boland and Angles 2010).

Some of the pyrethroids show reproductive toxicity in both males and females (Ben Abdallad et al. 2010) and some have negative effect on haematological and biochemical parameters (Khan et al. 2009). They are also known to induce oxidative stress in animal tissues (Nasuti et al. 2007).

Amitraz

Amitraz is used as an acaricide and tickicide which influences (activates) α_2 receptors in mammals. Manufacturers do not recommend administration of amitraz-based products to cats and Chihuahua and other toy-breed dogs. Adverse effects, common for all mammals, mediated by its effect on adrenergic receptors are sedation (may be prolonged for up to 72 hours), ataxia, central nervous system (CNS) depression, bradycardia, hypotension, hyperglycaemia (Plumb 1999). In cats, also respiratory depression, hypothermia, prolonged QT interval, arrhythmias were reported (Andrade et al. 2007). In horses, besides the above mentioned general adverse effects, also difficulties in chewing and swallowing, diminished cutaneous sensibility, diminished reflexes, stridor and abdominal breathing were observed (Duarte et al. 2003). A survey in humans revealed miosis, decreased gastrointestinal motility and transient liver enzymes elevation as other possible adverse effects (Veale et al. 2011). Hypothermia and torsades de pointes were recorded after amitraz suicidal intake in a man (Hu et al. 2010). In tortoises, main adverse effects included inappetence, changed defecation intervals and eye irritation (Burridge et al. 2002). A combination of amitraz with metaflumizone should be administered carefully as pemphigus foliaceus-like reaction of both local and systemic character was described in dogs, especially in large breed females (Oberkirchner et al. 2011).

Metronidazole

Metronidazole, a drug from nitroimidazole group, is used as an antiprotozoic and antibacterial (especially for anaerobes) agent. It is registered for pet animals and birds, but forbidden for the use in animals used for food production. Metronidazole exhibits plenty of adverse effects, including anorexia, nausea, vomiting and diarrhoea, neurological symptoms - especially cerebellar and vestibular dysfunction, changes in blood count and toxic action on liver (Hsu 2008). These symptoms may appear in acute overdose, but also during the chronic treatment with therapeutic doses (Plumb 1999). Reports on neurotoxicity are known for dogs, cats and also humans (Caylor and Cassimatis 2001, Evans et al. 2003, Olson et al. 2005, Kuriyama et al. 2011) but the mechanism of toxic action remains unclear. In overdose the spectrum of clinical signs involves also mydriasis, proprioception deficit, rigidity or seizures. Less common effects described in humans include pancreatitis, pseudomembranous colitis, peripheral neur-

The toxicity and adverse effects...

opathy (Caylor and Cassimatis 2001). Moreover, metronidazole was revealed as a potential teratogen in the studies on laboratory animals. It has not been proven in dogs and cats, but it is still not recommended to use this substance in pregnant animals (Plumb 1999). In a study on cats its genotoxicity at therapeutic doses was reported (Sekis et al. 2009).

Ionophores

Ionophores are a group of substances (e.g. salinomycin, lasalocid, monensin, maduramicin, semduramicin etc.) with similar properties which are used mainly as coccidiostatic agents. One of their important properties is their ability to bind with monovalent and divalent cations thus influencing and enhancing their movement across membranes and impairing their balance. This principle is responsible for both their efficacy in coccidia control and adverse effects occurrence. Electrolyte imbalances, changes in K⁺, Na⁺ and especially Ca²⁺ concentrations in cells lead to disturbances in muscle contractility, which might be fatal if cardiac muscle is affected. Another result of excessive calcium in cells can be induction of apoptosis. Calcium overload moreover contributes to the activation of phospholipase A2, endonucleases and proteases, and enhances intracellular signalling and release of neurotransmitters which is connected with possible cytotoxic effect (Kart and Bilgili 2008). The species extremely sensitive to the ionophores action are horse and other equids (Hsu 2008), but the cases of poisonings in cattle, sheep, turkeys, cats, dogs and rabbits were also described (Bastianello et al. 1996, van der Linde-Sipman et al. 1999, Segev et al. 2004, Aleman et al. 2007, Franca et al. 2009, Martino et al. 2009, Oruc et al. 2010). The off-label use is the main reason of these situations, followed by exchange of feed. Clinical signs - anorexia, dyspnoea, tachycardia, ataxia, recumbency and others are described. In cats salinomycin was described to cause peripheral polyneuropathy with paresis and paralysis (van der Linde-Sipman et al. 1999). Very often the poisoning is severe and leads to the death of affected animals. The attention should be paid also to the combination of these substances with other medicines. It is really dangerous to combine them with tiamulin which is a potent inhibitor of cytochrome P450 3A, enzyme necessary for the metabolism of many ionophores (Szucs et al. 2004), or the combination with macrolide antibiotics (Basaraba et al. 1999).

Analgesics and non-steroidal anti-inflammatory drugs

Acetaminophen (syn. paracetamol)

Acetaminophen is one of the most common drugs used in human medicine, and unfortunately also one of the drugs most commonly involved in both off-label administration and accidental poisoning of small animals. It belongs to the group of analgesics and antipyretics. Though there are acetaminophen preparations registered for animals (e.g. for pigs), the substance is generally not recommended for use in pet animals and in cats and ferrets it is contraindicated. Cats lack glucuronidation capacity necessary for the detoxification of acetaminophen metabolites, ferrets' activity of glucuronosyl-transferase is also low (Court 2001, Krishnaswamy et al. 2003). Dogs metabolize it less than humans too, so even in them it is not recommended (Plumb 1999).

In animals with the low capacity of glucuronidation there is an increased reliance on the sulfation for acetaminophen detoxification. The sulfation pathway is also of limited capacity and if becomes saturated, an alternate cytochrome P450 pathway of acetaminophen metabolism is used. This pathway produces highly reactive acetaminophen metabolite N-acetyl-p-benzoquinone imine (NAPQI), which is detoxified by glutathione conjugation. When the NAPQI is produced as the main metabolite of acetaminophen in large quantities, it overwhelms glutathione availability which leads to severe oxidative injury (Lascelles et al. 2007).

NAPQI binds to liver cellular proteins, disturbs their function, increases oxidative stress and leads to cell death. NAPQI also causes oxidation of ferrous iron to ferric iron, this leads to the formation of methaemoglobin. Cats are very sensitive to this type of damage as they have decreased amount of methaemoglobin-reductase in their red blood cells. Not only haem is affected by this metabolite, but also are sulfhydryl groups of protein part of haemoglobin. Cats have more (8) sulfhydryl groups in their globin part which again makes them more susceptible to erythrocyte injury compared to other species (Allen 2003). The degree of the damage is influenced by pre-existing glutathione levels and selenium concentration in the organism (MacNaughton 2003).

Typical signs of acetaminophen poisoning are anorexia, vomiting, salivation, apathy, dyspnoea, facial oedema. Recumbency, bleeding tendencies, icterus, and hypothermia were described too. In cats, due to the susceptibility to oxidative stress, also methaemoglobinaemia, Heinz bodies formation, hypoxia and cyanosis or brownish colour of mucosa occur. Death



comes as a result of hypoxia or due to hepatic failure.

In humans other unusual complications of this poisoning may occur. It is probable that similar adverse effects can be seen in animals too. Metabolic acidosis may appear early after the poisoning or during the hepatic failure. In severe form of intoxication with fulminant hepatic failure, cardiotoxicity (bradycardia, tachycardia, endocarditis), pulmonary toxicity (alveolar damage), thrombocytopaenia and abnormal platelet function, severe hypoglycaemia and renal toxicity (acute tubular necrosis and kidney failure) can appear (Jones and Prescott 1997).

Non-steroidal anti-inflammatory drugs

Non-steroidal anti-inflammatory drugs (NSAIDs) are the most widely used analgesic substances in both human and veterinary medicine. In the management of animal pain they gained their position in 1990s. Acute pain in quite easy to recognise, but chronic pain is often under-diagnosed in animals. Choice of a proper substance, dosage and application regimen can be a hard task for a veterinarian, as many adverse effects and interspecies differences in most of the NSAID substances exist among animals. The treatment is especially problematic in cats, as there are no data supporting safety during the chronic use of these substances in them (Lascelles et al. 2007).

NSAIDs work predominantly by inhibiting cyclooxygenases (COX) thus decreasing the production of prostaglandins (PGE). In general, it is believed that COX1 is the constitutive form of the enzyme, necessary for the regulation of physiological functions, while COX2 is the inducible form of the enzyme synthesised at the place of inflammation. However, there is evidence that COX2 is also a constitutive enzyme in CNS, kidney and reproductive system (Lascelles et al. 2007). Moreover, the drug selectivity for different COX forms can differ between animal species (Brideau et al. 2001). Both desired analgesic and anti-inflammatory effects and toxic/adverse effects are caused by the usually reversible (and in acetylsalicylic acid irreversible) inhibition of COX. Leukotrienes, produced in higher amounts from arachidonic acid by lipoxygenase due to COX inhibition, can contribute to the gastrotoxicity of NSAIDs (Alvaro-Gracia 2004).

Big interspecies differences in pharmacokinetics of NSAIDs have been reported. Some of NSAIDs (acetylsalicylic acid, carprofen) are metabolised in liver and excreted after conjugation with glucuronides. Based on the knowledge of decreased capability of glucuronidation in cats and ferrets (Court 2001, Krishnaswamy et al. 2003), it is clear that those substances will be contraindicated in them. On the other hand, substances metabolised via oxidation as meloxicam and piroxicam do not cause any elimination problem in cats. Interestingly, some of the substances verifiably metabolised by glucuronidation in dogs (flunixin, ketoprofen) are metabolized via different mechanisms in cats (Lascelles et al. 2007).

The most common toxic effects connected with NSAIDs administration involve gastrointestinal effects, renal effects, hepatic effects and influence on clotting function.

Gastrointestinal ulceration occurs due to the inhibition of PGE_2 synthesis and decrease in the production of mucosal protective substances as bicarbonates and mucus. Adverse vascular effects (vasoconstriction) may contribute to the situation. Elevated gastrin appears in cats with NSAID-induced renal failure and this increases the risk of ulceration (Lascelles et al. 2007).

Nephrotoxicity is related to the inhibition of prostaglandins present in kidneys, which are necessary for the regulation of salt and water balance, vascular tone, blood flow and renin secretion. Prostaglandins under physiological conditions promote vasodilatation, and their effect is required especially in hypovolaemia and decreased blood pressure. NSAIDs (including new generation of COX2 selective inhibitors) effect on prostaglandin synthesis may result in the increase of blood pressure and this effect causes that they interfere with most of the anti-hypertension drugs (Cheng and Harris 2005). Vasoconstriction of the renal vessels and decreased renal blood flow can consequently lead to acute renal failure and death (Lascelles et al. 2007).

Hepatotoxicity induced by NSAIDs is rare, but serious adverse effect which may occur. In dogs, it has been described after repetitive administration of carprofen (MacPhail et al. 1998). Its mechanism is not clear, but some studies suggest immunological background as acyl glucuronide metabolites of NSAIDs can form adducts with liver proteins (Bailey and Dickinson 2003).

Decreased coagulation is the result of the lack of thromboxane A_2 in the platelets (which cannot aggregate) after the administration of COX1 inhibitors. On the other hand, inhibition of prostacycline production by selective COX2 inhibitors (coxibs) may lead to opposite effect which is increased intravascular coagulation and higher risk of infarction (Das 2005, Krötz et al. 2005).

Acetylsalicylic acid is a traditional substance used for its antipyretic and analgesic properties. This substance should be used cautiously, as it shows many drug interactions. Its irreversible effect on COX causes especially bleeding complications, be-



The toxicity and adverse effects...

cause platelets cannot synthesise new enzymes and thrombocytes have to be completely renewed for the restoration of coagulation balance (Lascelles et al. 2007). In an overdose, hyperthermia, initial alkalosis followed by a profound metabolic acidosis, muscular weakness, pulmonary and cerebral oedema, seizures and mineral imbalance appear (Plumb 1999). Salicylates are suspected teratogens. In carprofen, a risk of hepatic and renal damage exists mainly in geriatric patients, in dogs 1/3 of hepatic damage cases was described in Labrador retriever (Plumb 1999). Also gastric lesions and increased bleeding time were observed after chronic treatment in dogs (Luna et al. 2007). Ibuprofen in dogs typically causes renal impairment and gastrointestinal ulceration to which especially German shepherds are sensitive (Poortinga and Hungerford 1998). Ferret is another species very susceptible to ibuprofen intoxication. The pathophysiology of ibuprofen toxicity is unknown in ferrets, but the clinical signs after the ingestion are usually severe and involve depression, ataxia, recumbency, tremors, further gastrointestinal effects and renal damage (Richardson and Balabuszko 2001). Phenylbutazone belongs to the older NSAIDs. It is registered for the use in dogs and horses, but banned in food-producing animals. Foals and ponies are very sensitive to it, and often develop hypoproteinaemia and gastrointestinal ulceration after its administration. Decreased mineral apposition rate and bone healing rate (Rohde et al. 2000), and neutropenia (McConnico et al. 2008) were detected in horses treated with phenylbutazone. In humans, phenylbutazone is described to cause aplastic anaemia, hypersensitivity reactions and neurological effects. Blood dyscrasias have been observed also in dogs. In overdose, except all common toxic effects, also metabolic acidosis, seizures and hypotension crisis have been described (Plumb 1999). Nimesulide is a new substance from the group of NSAIDs which is not registered for the use in animals in the Czech Republic. It has been reported to cause severe to fatal non dose-related hepatotoxicity in humans (Merlani et al. 2001, Dastis et al. 2007, Walker et al. 2008). Biliary injury and renal failure after the administration of high doses of this substance were described also in a cat (Borku et al. 2008). Diclofenac is approved for the use in horses. Its toxicity to birds, especially renal adverse effects, was reported. This toxicity is highly species-dependent with some of the species being very susceptible and doses even lower than therapeutic can be fatal to them (Hussain et al. 2008). Surprisingly, even secondary poisoning by diclofenac in carrion eaters has been revealed (Oaks et al. 2004). New COX2 specific drugs are called coxibs and their second generation is considered safe with minimal toxic properties and risk of adverse effects. Despite their generally positive profile they were reported to cause gastrointestinal adverse effects, especially in higher doses (Lascelles et al. 2005, Goodman et al. 2009, Krautmann et al. 2009, Case et al. 2010, Autefage et al. 2011), and occasionally to cause liver injury (El Hajj et al. 2009). In laboratory animals their possible hepatotoxicity and nephrotoxicity was revealed (Kockaya et al. 2010).

Others

Antifungal agents belonging to azole group are now commonly used for the therapy of both topical and systemic mycoses. Imidazoles usually undergo very strong "first pass effect" and do not reach therapeutic concentrations in the body, so they are preferably used for topical mycoses. Triazoles serve as a systematic treatment. Most of the substances influence cytochromes P450 (Shah et al. 2009) and some of them also P-glycoprotein and may exhibit many drug interactions (KuKanich 2008). Toxicity and adverse effects are often connected with gastrointestinal tract and liver damage and teratogenic properties. Itraconazole in higher doses may lead to the manifestation of hepatotoxicity in dogs, also skin lesions and vasculitis were observed. In cats, hepatotoxicity and depression may be seen. Ketoconazole inhibits the production of testosterone and can cause infertility. Hepatotoxicity, both idiosyncrastic and dose-related is possible and cats are very sensitive to the hepatic damage caused by ketoconazole (Plumb 1999).

Loperamide is an opioid substance with peripheral effect which is generally not approved for the use in animals. Its off-label use by veterinarians is infrequent, but in the literature available the substance is recommended for veterinary practice by several authors who describe its advantages (Folliot and Kolf-Clauw 2004, Kim et al. 2004). On the other hand, there are also reports on its adverse effects and poisonings in animals. Loperamide can be very dangerous for the animals with MDR1 gene mutation for P-glycoprotein in which it crosses blood brain barrier and causes central nervous system toxicity (Hugnet et al. 1996, Hernandez and Blot 2001, Sartor et al. 2004). Moreover, due to its influence on P-glycoprotein and cytochromes P450, loperamide exhibits many drug interactions and has many contraindications - in patients with hypothyroidism, renal and adrenocortical insufficiency, in intoxications, increased cranial pressure, acute abdominal conditions, respiratory dysfunction, hepatopathic encephalopathy. Dogs can develop sedation, paralytic ileus, toxic megacolon, pancreatitis. In cats, possible excitatory behaviour due to the opioid structure of the drug should be taken into consideration (Plumb 1999). Its administration in humans might be associated with a prolonged urinary retention (Focarelli et al. 2007).

Zolpidem belongs to the group of hypnotic drugs used for the treatment of insomnia in humans. It has also sedative and anxiolytic properties. As its half-life is very short in humans, it is believed this substance has a low potential for abuse. Zolpidem becomes prescribed with increasing frequency and increasing are also reports on animals poisoned with it. The substance is pharmacologically similar to benzodiazepines. Clinical signs of poisoning involve ataxia, lethargy, weakness, but sometimes paradoxical reactions can be seen – CNS stimulation, hyperactivity, tremors. Also vomiting, hypersalivation, hyperthermia, dyspnoea and paresis have been noted. Fortunately no fatal cases were described (Richardson et al. 2002, Czopowicz et al. 2010).

Conclusion

Much more is needed to be done to raise awareness of veterinarians, pharmacists and also pet owners to the problem of drugs adverse reactions, off-label use and inter-species differences. The treatment of poisoned or overdosed animal can be expensive, especially if an animal has to be hospitalised for several days, or if the treatment lasts for several weeks or months or the consequences of the health damage are irreversible and require further specific treatment, surgery, diet etc.

Many drug effects are not known or are considered unimportant as there is not a general knowledge of them and their frequency because these situations are under-reported. Cases may not be reported because the treating veterinarian does not require advice on treatment, does not think about reporting known facts or minor problems or does not have time to report the case immediately and forgets it later. In some cases the veterinarian is not sure about the identification of the causing agent. Also owners very often do not report the side effects or deaths to their veterinarian.

These misuse and accidents could be avoided through further education of veterinarians, pharmacists and general public, using modern and reliable sources of information available to everyone, by appealing on the importance of proper reports on poisoning cases and adverse effects to responsible authorities and publishing such cases in expert journals. Manufacturers should improve safety warnings and proper labelling of their products.

References

- Al-Ahmad A, Daschner FD, Kummerer K (1999) Biodegradability of cefotiam, ciprofloxacin, meropenem, penicillin G, and sulfamethoxazole and inhibition of waste water bacteria. Arch Environ Contam Toxicol 37: 158-163.
- Aleman M, Magdesian KG, Peterson TS, Galey FD (2007) Salinomycin toxicoses in horses. J Am Vet Med Assoc 230: 1822-1826.
- Allen AL (2003) The diagnosis of acetaminophen toxicosis in a cat. Can Vet J 44: 509-510.
- Alvaro-Gracia JM (2004) Licofelone-clinical update on a novel LOX/COX inhibitor for the treatment of osteoarthritis. Rheumatology 43: i21-i25.
- Anadon A, Martinez-Larranaga MR, Martinez MA (**2009**) Use and abuse of pyrethrins and synthetic pyrethroids in veterinary medicine. Vet J 182: 7-20.
- Andrade SF, Sakate M, Laposy CB, Valente SF, Bettanim VM, Rodrigues LT, Marcicano J (2007) Effects of experimental amitraz intoxication in cats. Arq Bras Med Vet Zootec 59: 1236-1244.
- Asteinza J, Camacho-Carranza R, Reyes-Reyes RE, Dorado-Gonzales V, Espinoza-Aguirre JJ (2000) Induction of cytochrome P450 enzymes by albendazole treatment in the rat. Environ Toxicol Pharmacol 9: 31-37.
- Autefage A, Palissier FM, Asimus E, Pepin-Richard C (2011) Long-term efficacy and safety of firocoxib in the treatment of dogs with osteoarthritis. Vet Rec 168: 617.
- Bailey MJ, Dickinson RG (2003) Acyl glucuronide reactivity in perspective: biological consequences. Chem Biol Interact 145: 117-137.
- Baliharova V, Velik J, Savlik M, Szotakova B, Lamka J, Tahotna L, Skalova L (2004) The effects of fenbendazole, flubendazole and mebendazole on activities of hepatic cytochromes P450 in pig. J Vet Pharmacol Ther 27: 85-90.
- Basaraba RJ, Oehme FW, Vorhies MW, Stokka GL (1999) Toxicosis in cattle from concurrent feeding of monensin and dried distiller's grains contaminated with macrolide antibiotics. J Vet Diagn Invest 11: 79-86.
- Bastianello SS, McGregor HL, Penrith ML, Fourie N (1996) A chronic cardiomyopathy in feedlot cattle attributed to toxic levels of salinomycin in the feed. J S Afr Vet Assoc 67: 38-41.
- Ben Abdallah F, Hamden K, Galeraud-Denis I, El Feki A, Kesdes-Ammar L (2010) An in vitro study on reproductive toxicology of deltamethrin on rat spermatozoa. Andrologia 42: 254-259.
- Boland LA, Angles JM (**2010**) Feline permethrin toxicity: retrospective study of 42 cases. J Feline Med Surg 12: 61-71.
- Bonar CJ, Lewandowski AH, Schaul J (2003) Suspected fenbendazole toxicosis in 2 vulture species (*Gyps africanus*, *Torgos tracheliotus*) and marabou storks (*Leptoptilos crumeniferus*). J Avian Med Surg 17: 16-19.
- Borku MK, Guzel M, Karakurum MC, Ural K, Aktas S (2008) Nimesulide-induced acute biliary tract injury and renal failure in a kitten: a case report. Vet Med-Czech 53: 169-172.
- Brideau C, Van Staden C, Chan CC (**2001**) In vitro effects of cyclooxygenase inhibitors in whole blood of horses, dogs, and cats. Am J Vet Res 62: 1755-1760.
- Burridge MJ, Peter TF, Allan SA, Mahan SM (2002) Evaluation of safety and efficacy of acaricides for control of the



African tortoise tick (*Amblyomma marmoreum*) on leopard tortoises (*Geochelone pardalis*). J Zoo Wildl Med 33: 52-57.

- Carlsson G, Patring J, Ulleras E, Oskarsson A (**2011**) Developmental toxicity of albendazole and its three main metabolites in zebrafish embryos. Reprod Toxicol 32: 129-137.
- Case JB, Fick JL, Rooney MB (**2010**) Proximal duodenal perforation in three dogs following deracoxib administration. J Am Anim Hosp Assoc 46: 255-258.
- Caylor KB, Cassimatis MK (2001) Metronidazole neurotoxicosis in two cats. J Am Anim Hosp Assoc 37: 258-262.
- Cheng HF, Harris RC (2005) Renal effects of non-steroidal anti-inflammatory drugs and selective cyclooxygenase-2 inhibitors. Curr Pharm Des 11: 1795-1804.
- Court MH (2001) Acetaminophen UDP-glucuronosyltransferase in ferrets: species and gender differences, and sequence analysis of ferret UGT1A6. J Vet Pharmacol Ther 24: 415-422.
- Crouse BA, Ghoshdastidar AJ, Tong AZ (2012) The presence of acidic and neutral drugs in treated sewage effluents and receiving waters in the Cornwallis and Annapolis River watersheds and the Mill CoveSewage Treatment Plant in Nova Scotia, Canada. Environ Res 112: 92-99.
- Czopowicz M, Szalus-Jordanow O, Frymus T (2010) Zolpidem poisoning in a cat. Aust Vet J 88: 326-327.
- Das UN (2005) COX-2 inhibitors and metabolism of essential fatty acids. Med Sci Monit 11: RA233-RA237.
- Dastis SN, Rahier J, Lerut J, Geubel AP (2007) Liver transplantation for nonsteroidal anti-inflammatory drug-induced liver failure: nimesulide as the first implicated compound. Eur J Gastroenterol Hepatol 19: 919-922.
- Duarte MD, Peixoto PV, Bezerra PS, de Oliveira KD, Loretti AP, Tokarnia CH (**2003**) Natural and experimental poisoning by amitraz in horses and donkey: Clinical aspects (in Portuguese). Pesqui Vet Bras 23: 105-118.
- El Hajj II, Malik SM, Alwakeel HR, Shaikh OS, Sasatomi E, Kandil HM (**2009**) Celecoxib-induced cholestatic liver failure requiring orthotopic liver transplantation. World J Gastroenterol 15: 937-3939.
- El-Makawy A, Radwan HA, Ghaly IS, Abd El-Raouf A (2006) Genotoxical, teratological and biochemical effects of anthelmintic drug oxfendazole Maximum Residue Limit (MRL) in male and female mice. Reprod Nutr Dev 46: 139-156.
- Evans J, Levesque D, Knowles K, Longshore R, Plummer S (2003) Diazepam as a treatment for metronidazole toxicosis in dogs: A retrospective study of 21 cases. J Vet Intern Med 17: 304-310.
- Fent K, Weston AA, Caminada D (2006) Ecotoxicology of human pharmaceuticals. Aquat Toxicol 76: 122-159.
- Focarelli B, Ausili E, Tabacco F, Rendeli C (2007) Loperamide cause of prolonged urinary retention after acute gastroenteritis. Eur Rev Med Pharmacol Sci 11: 65-67.
- Folliot C, Kolf-Clauw M (2004) Treatment of chronic inflammatory intestinal disease with human medicines in dogs and cats (in French). Point Veterinaire 35: 18+.
- Franca TN, Nogueira VA, Yamasaki EM, Caldas SA, Tokarnia CH, Peixoto PV (2009) Accidental monensin poisoning in sheep in Rio de Janeiro state (in Portuguese). Pesqui Vet Bras 29: 743-746.

- Gary AT, Kerl ME, Wiedmeyer CE, Turnquist SE, Cohn LA (2004) Bone marrow hypoplasia associated with fenbendazole administration in a dog. J Am Anim Hosp Assoc 40: 224-229.
- Geyer J, Klintzsch S, Meerkamp K, Wohlke A, Distl O, Moritz A, Petzinger E (2007) Detection of the nt230(del4) MDR1 mutation in White Swiss Shepherd dogs: case reports of doramectin toxicosis, breed predisposition, and microsatellite analysis. J Vet Pharmacol Ther 30: 482-485.
- Gokce HI, Gunes V, Erdogan HM, Citil M, Akca A, Yuksek N (2004) The effects of levamisole poisoning on the haematological and biochemical parameters in dogs (in German). Dtsch Tierarztl Wochenschr 111: 81-85.
- Goodman L, Torres B, Punke J, Reynolds L, Speas A, Ellis A, Budsberg S (2009) Effects of firocoxib and tepoxalin on healing in a canine gastric mucosal injury model. J Vet Intern Med 23: 56-62.
- Gozalo AS, Schwiebert RS, Lawson GW (2006) Mortality associated with fenbendazole administration in pigeons (*Columba livia*). J Am Assoc Lab Anim Sci 45: 63-66.
- Hainzl D, Cole LM, Casida JE (1998) Mechanisms for selective toxicity of fipronil insecticide and its sulfone metabolite and desulfinyl photoproduct. Chem Res Toxicol 11: 1529-1535.
- Hautekeete LA, Khan SA, Hales WS (**1998**) Ivermectin toxicosis in a zebra. Vet Hum Toxicol 40: 29-31.
- Hernandez J, Blot S (2001) Loperamide poisoning in a Collie (in French). Point Veterinaire 32: 58+.
- Hopper K, Aldrich J, Haskins SC (2002) Ivermeetin toxicity in 17 collies. J Vet Intern Med 16: 89-94.
- Hsu WH (Ed.) (2008) Handbook of Veterinary Pharmacology, 1 ed., Wiley-Blackwell, Ames, 550 p.
- Hu SY, Hsu CL, Tsan YT, Hung DZ, Hu WH, Li HP (**2010**) Torsades de pointes in amitraz poisoning. Resuscitation 81: 366-367.
- Hugnet C, Cadore JL, Buronfosse F, Pineau X, Mathet T, Berny PJ (1996) Loperamide poisoning in the dog. Vet Hum Toxicol 38: 31-33.
- Hussain I, Khan MZ, Khan A, Javed I, Saleemi MK (**2008**) Toxicological effects of diclofenac in four avian species. Avian Pathol 37: 315-321.
- Jones AL, Prescott LF (1997) Unusual complications of paracetamol poisoning. QJM 90: 161-168.
- Kart A, Bilgili A (2008) Ionophore antibiotics: toxicity, mode of action and neurotoxic aspect of carboxylic ionophores. J Anim Vet Adv 7: 748-751.
- Kenny PJ, Vernau KM, Puschner B, Maggs DJ (**2008**) Retinopathy associated with ivermectin toxicosis in two dogs. J Am Vet Med Assoc 233: 279-284.
- Khan A, Faridi HAM, Ali M, Khan MZ, Siddique M, Hussain I, Ahmad M (**2009**) Effects of cypermethrin on some clinico-hemato-biochemical and pathological parameters in male dwarf goats (*Capra hircus*). Exp Toxicol Pathol 61: 151-160.
- Khan SA, Kuster DA, Hansen SR (**2002**) A review of moxidectin overdose cases in equines from 1998 through 2000. Vet Hum Toxicol 44: 232-235.
- Kim KA, Chung JG, Jung DH, Park JY (**2004**) Identification of cytochrome P450 isoforms involved in the metabolism of loperamide in human liver microsomes. Eur J Clin Pharmacol 60: 575-581.
- Kockaya EA, Selmanoglu G, Kismet K, Akay MT (2010) Pathological and biochemical effects of therapeutic and



www.journals.pan.pl

supratherapeutic doses of celecoxib in Wistar albino male rats. Drug Chem Toxicol 33: 410-414.

- Krautmann MJ, Boucher JF, Cox SR, Savides MC, Stegemann MR (2009) Target animal safety studies of mavacoxib in dogs. J Vet Pharmacol Therap 32(S): 59-127.
- Krishnaswamy S, Duan SX, von Moltke LL, Greenblatt DJ, Sudmeier JL, Bachovchin WW, Court MH (2003) Serotonin (5-hydroxytryptamine) glucuronidation in vitro: assay development, human liver microsome activities and species differences. Xenobiotica 33: 169-180.
- Krotz F, Schiele TM, Klauss V, Sohn HY (**2005**) Selective COX-2 inhibitors and risk of myocardial infarction. J Vasc Res 42: 312-324.
- KuKanich B (2008) A review of selected systemic antifungal drugs for use in dogs and cats. Vet Med 103: 41-50.
- Kupper J, Naegeli H, Eser MW (**2010**) Common poisonings in the horse (in German). Prakt Tierarzt 91: 492-498.
- Kuriyama A, Jackson JL, Doi A, Kamiya T (2011) Metronidazole-induced central nervous system toxicity: a systematic review. Clin Neuropharmacol 34: 241-247.
- Lascelles BDX, Blikslager AT, Fox SM, Reece D (2005) Gastrointestinal tract perforation in dogs treated with a selective cyclooxygenase-2 inhibitor: 29 cases (2002--2003). J Am Vet Med Assoc 227: 1112-1117.
- Lascelles BDX, Court MH, Hardie EM, Robertson SA (2007) Nonsteroidal anti-inflammatory drugs in cats: a review. Vet Anaesth Analg 34: 228-250.
- Leghait J, Gayrard V, Toutain PL, Picard-Hagen N, Viguie C (**2010**) Is the mechanisms of fipronil-induced thyroid disruption specific of the rat: Re-evaluation of fipronil thyroid toxicity in sheep? Toxicol Lett 194: 51-57.
- Luna SPL, Basilio AC, Steagall PVM, Machado LP, Moutinho FQ, Takahira RK, Brandao CVS (2007) Evaluation of adverse effects of long-term oral administration of carprofen, etodolac, flunixin meglumine, ketoprofen, and meloxicam in dogs. Am J Vet Res 68: 258-264.
- MacNaughton SM (2003) Acetaminophen toxicosis in a Dalmatian. Can Vet J 44: 142-144.
- MacPhail CM, Lappin MR, Meyer DJ, Smith SG, Webster CRL, Armstrong PJ (1998) Hepatocellular toxicosis associated with administration of carprofen in 21 dogs. J Am Vet Med Assoc 212: 1895-1901.
- Martino PE, Parrado E, Sanguinetti R, Espinoza C, Debenedetti R, Di Benedetto NM, Cisterna C, Gomez P (2009) Short communication: Massive mortality in rabbits by maduramicin poisoning. World Rabbit Sci 17: 45-48.
- McConnico RS, Morgan TW, Williams CC, Hubert JD, Moore RM (2008) Pathophysiologic effects of phenylbutazone on the right dorsal colon in horses. Am J Vet Res 69: 1496-1505.
- Merlani G, Fox M, Oehen HP, Cathomas G, Renner EL, Fattinger K, Schneemann M, Kullak-Ublick GA (**2001**) Fatal hepatotoxicity secondary to nimesulide. Eur J Clin Pharmacol 57: 321-326.
- Merola V, Khan S, Gwaltney-Brant S (**2009**) Ivermectin toxicosis in dogs: a retrospective study. J Am Anim Hosp Assoc 45: 106-111.
- Muhammad G, Abdul J, Khan MZ, Saqib M (**2004**) Use of neostigmine in massive ivermectin toxicity in cats. Vet Hum Toxicol 46: 28-29.
- Muntener CR, Bruckner L, Sturer A, Althaus FR, Caduff-Janosa P (2010) Vigilance for veterinary medici-

nal products: declarations of adverse reactions in the year 2009 (in German). Schweiz Arch Tierheilkd 152: 575-583.

- Nasuti C, Cantalamessa F, Daly CJ, McGrath JC (**2007**) Alterations in rabbit aorta induced by types I and II pyrethroids. Environ Toxicol Pharmacol 23: 250-253.
- Neff MW, Robertson KR, Wong AK, Safra N, Broman KW, Slatkin M, Mealey KL, Pedersen NC (**2004**) Breed distribution and history of canine mdr1-1Δ, a pharmacogenetic mutation that marks the emergence of breeds from the collie lineage. Proc Natl Acad Sci USA 101: 11725-11730.
- New pesticide fact sheet fipronil. Obtained on 2nd March 2012 from http://nepis.epa.gov/EPA/html/DLwait.htm? url=/Adobe/PDF/P1001KCY.PDF.
- Oaks JL, Gilbert M, Virani MZ, Watson RT, Meteyer CU, Rideout BA, Shivaprasad HL, Ahmed S, Chaudhry MJI, Arshad M, Mahmood S, Ali A, Khan AA (2004) Diclofenac residues as the cause of vulture population decline in Pakistan. Nature 427: 630-633.
- Oberkirchner U, Linder KE, Dunston S, Bizikova P, Olivry T (**2011**) Metaflumizone-amitraz (Promeris)-associated pustular acantholytic dermatitis in 22 dogs: evidence suggests contact drug-triggered pemphigus foliaceus. Vet Dermatol 22: 436-448.
- Oh SJ, Park J, Lee MJ, Park SY, Lee JH, Choi K (2006) Ecological hazard assessment of major veterinary benzimidazoles: acute and chronic toxicities to aquatic microbes and invertebrates. Environ Toxicol Chem 25: 2221-2226.
- Ohi M, Dalsenter PR, Andrade AJM, Nascimento AJ (2004) Reproductive adverse effects of fipronil in Wistar rats. Toxicol Lett 146: 121-127.
- Okamura M, Watanabe T, Kashida Y, Machida N, Mitsumori K (**2004**) Possible mechanisms underlying the testicular toxicity of oxfendazole in rats. Toxicol Pathol 32: 1-8.
- Olson EJ, Morales SC, McVey AS, Hayden DW (**2005**) Putative metronidazole neurotoxicosis in a cat. Vet Pathol 42: 665-669.
- Oruc HH, Cangul IT, Cengiz M, Yilmaz R (**2010**) Acute lasalocid poisoning in calves associated with off-label use. J Vet Pharmacol Ther 34: 187-189.
- Pancarci SM, Gungor O, Gurbulak K, Cenesiz M, Kaya M, Cenesiz S, Guzeloglu A (2007) Effects of levamisole on pregnancy in ewes. Bull Vet Inst Pulawy 51: 253-256.
- Peveling R, Demba SA (2003) Toxicity and pathogenicity of Metarhizium anisopliae var. acridum (Deuteromycotina, Hyphomycetes) and fipronil to the fringe-toed lizard Acanthodactylus dumerili (Squamata : Lacertidae). Environ Toxicol Chem 22: 1437-1447.
- Plumb DC (Ed.) (1999) Veterinary Drug Handbook, 3 ed., Iowa State University Press, Ames, 750 p.
- Poortinga EW, Hungerford LL (**1998**) A case-control study of acute ibuprofen toxicity in dogs. Prev Vet Med 35: 115-124.
- Price RJ, Scott MP, Walters DG, Stierum RH, Groten JP, Meredith C, Lake BG (2004) Effects of thiabendazole on some rat hepatic xenobiotic metabolising enzymes. Food Chem Toxicol 42: 899-908.
- Rehni AK, Singh TG (**2010**) Levamisole-induced reduction in seizure threshold: a possible role of nicotinic acetylcholine receptor-mediated pathway. Naunyn Schmiedebergs Arch Pharmacol 382: 279-285.

190

The toxicity and adverse effects...

- Report of adverse experiences for veterinary medicines and agricultural chemicals, Calendar year 2009. Document obtained on 2nd March 2012 from www.apvma.gov.au.
- Richardson JA, Balabuszko RA (2001) Ibuprofen ingestion in ferrets: 43 cases (January 1996-March 2000). J Vet Emerg Crit Car 11: 53-58.
- Richardson JA, Gwaltney-Brant SM, Albretsen JC, Khan SA, Porter JA (**2002**) Clinical syndrome associated with zolpidem ingestion in dogs: 33 cases (January 1998-July 2000). J Vet Intern Med 16: 208-210.
- Rohde C, Anderson DE, Bertone AL, Weisbrode SE (**2000**) Effects of phenylbutazone on bone activity and formation in horses. Am J Vet Res 61: 537-543.
- Sartor LL, Bentjen SA, Trepanier L, Mealey KL (2004) Loperamide toxicity in a collie with the MDR1 mutation associated with ivermectin sensitivity. J Vet Intern Med 18: 117-118.
- Segev G, Baneth G, Levitin B, Shlosberg A, Aroch I (**2004**) Accidental poisoning of 17 dogs with lasalocid. Vet Rec 155: 174-176.
- Sekis I, Ramstead K, Rishniw M, Schwark WS, McDonough SP, Goldstein RE, Papich M, Simpson KW (2009) Single-dose pharmacokinetics and genotoxicity of metronidazole in cats. J Feline Med Surg 11: 60-68.
- Shah SS, Sasaki K, Hayashi Y, Motoyama S, Helmi AR, Khalil WF, Shimoda M (2009) Inhibitory effects of ketoconazole, cimetidine and erythromycin on hepatic CYP3A activities in cats. J Vet Med Sci 71: 1151-1159.
- Stark JD, Vargas RI (**2005**) Toxicity and hazard assessment of fipronil to *Daphnia pulex*. Ecotoxicol Environ Saf 62: 11-16.
- Stehr CM, Linbo TL, Incardona JP, Scholz NL (**2006**) The developmental neurotoxicity of fipronil: notochord degeneration and locomotor defects in zebrafish embryos and larvae. Toxicol Sci 92: 270-278.
- Sutton NM, Bates N, Campbell A (2007) Clinical effects and outcome of feline permethrin spot-on poisonings reported to the Veterinary Poisons Information Service (VPIS), London. J Feline Med Surg 9: 335-339.
- Swor TM, Whittenburg JL, Chaffin MK (2009) Ivermectin toxicosis in three adult horses. J Am Vet Med Assoc 235: 558-562.
- Szucs G, Tamasi V, Laczay P, Monostory K (2004) Biochemical background of toxic interaction between tiamulin and monensin. Chem Biol Interact 147: 151-161.
- Tada Y, Fujitani T, Yano N, Yuzawa K, Nagasawa A, Aoki N, Ogata A, Yoneyama M (2001) Chronic toxicity of thiabendazole (TBZ) in CD-1 mice. Toxicology 169: 163-176.

- Tada Y, Fujitani T, Yoneyama M (**1996**) Subchronic toxicity of thiabendazole (TBZ) in ICR mice. Food Chem Toxicol 34: 709-716.
- Tang J, Usmani KA, Hodgson E, Rose RL (**2004**) In vitro metabolism of fipronil by human and rat cytochrome P450 and its interactions with testosterone and diazepam. Chem Biol Interact 147: 319-329.
- Teruel MT, Felipe AE, Solana HD, Sallovitz JM, Lanusse CE (**2003**) Placental and fetal toxicity of albendazole sulphoxide in Wistar rats. Vet Hum Toxicol 45: 131-136.
- Uzlu E, Uzun M, Yapar K, Citil M, Erdogan HM (**2007**) QT and QTc prolongation and decreased heart rate after IV administration of levamisole hydrochloride in conscious rabbits. Bull Vet I Pulawy 51: 631-634.
- van der Linde-Sipman JS, van den Ingh TSGAM, van Nes JJ, Verhagen H, Kersten JGTM, Beynen AC, Plekkringa R (1999) Salinomycin-induced polyneuropathy in cats: morphologic and epidemiologic data. Vet Pathol 36: 152-156.
- Veale DJ, Wium CA, Muller GJ (2011) Amitraz poisoning in South Africa: a two year survey (2008-2009). Clin Toxicol 49: 40-44.
- Vidau C, Gonzales-Polo RA, Niso-Santano M, Gomez-Sanchez R, Bravo-San Pedro JM, Pizarro-Estrella E, Blasco R, Brunet JL, Belzunces LP, Fuentes JM (2011) Fipronil is a powerful uncoupler of oxidative phosphorylation that triggers apoptosis in human neuronal cell line SHSY5Y. Neurotoxicology 32: 935-943.
- Walker SL, Kennedy F, Niamh N, McCormick PA (2008) Nimesulide associated fulminant hepatic failure. Pharmacoepidemiol Drug Saf 17: 1108-1112.
- Weber MA, Miller MA, Neiffer DL, Terrell SP (2006) Presumptive fenbendazole toxicosis in North American porcupines. J Am Vet Med Assoc 228: 1240-1242.
- Weber MA, Terrell SP, Neiffer DL, Miller MA, Mangold BJ (2002) Bone marrow hypoplasia and intestinal crypt cell necrosis associated with fenbendazole administration in five painted storks. J Am Vet Med Assoc 221: 417-419.
- Webster M (**1999**) Product warning: Frontline. Aust Vet J 77: 202.
- Xavier FG, Kogika MM, Spinosa HD (2002) Common causes of poisoning in dogs and cats in a Brazilian veterinary teaching hospital from 1998-2000. Vet Hum Toxicol 44: 115-116.
- Yas-Natan E, Shamir M, Kleinbart S, Aroch I (2003) Doramectin toxicity in a collie. Vet Rec 153: 718-720.
- Yoshimura H (2003) Effect of oral dosing vehicles on the developmental toxicity of flubendazole in rats. Reprod Toxicol 17: 377-385.